Submitted: 18.11.2016 Accepted: 20.12.2016 Published: 29.12.2017

Chest wall – underappreciated structure in sonography. Part II: Non-cancerous lesions

Andrzej Smereczyński, Katarzyna Kołaczyk, Elżbieta Bernatowicz

Self-education Sonography Group, Genetics Division, Pomeranian Medical University, Szczecin, Poland

Correspondence: Katarzyna Kołaczyk, Self-education Sonography Group, Genetics Division, Pomeranian Medical University, ul. Połabska 4, 70-115 Szczecin, Poland, tel.: 695 763 009, e-mail: kolaczyk@radiologia.szczecin.pl

DOI: 10.15557/JoU.2017.0040

Keywords Abstract

anomalies, fractures, inflamed ribs, sternum, sternoclavicular joints, scapula

The chest wall is a vast and complex structure, hence the wide range of pathological conditions that may affect it. The aim of this publication is to discuss the usefulness of ultrasound for the diagnosis of benign lesions involving the thoracic wall. The most commonly encountered conditions include sternal and costal injuries and thoracic lymphadenopathy. Ultrasound is very efficient in identifying the etiology of pain experienced in the anterior chest wall following CPR interventions. Both available literature and the authors' own experience prompt us to propose ultrasound evaluation as the first step in the diagnostic workup of chest trauma, as it permits far superior visualization of the examined structures compared with conventional radiography. Sonographic evaluation allows correct diagnosis in the case of various costal and chondral defects suspicious for cancer. It also facilitates diagnosis of such conditions as degenerative lesions, subluxation of sternoclavicular joints (SCJs) and inflammatory lesions of various etiology and location. US may be used as the diagnostic modality of choice in conditions following thoracoscopy or thoracotomy. It may also visualize the fairly common sternal wound infection, including bone inflammation. Slipping rib syndrome, relatively little known among clinicians, has also been discussed in the study. A whole gamut of benign lesions of thoracic soft tissues, such as enlarged lymph nodes, torn muscles, hematomas, abscesses, fissures, scars or foreign bodies, are all easily identified on ultrasound, just like in other superficially located organs.

The chest wall is a vast and complex structure where a whole range of pathological conditions may be encountered, with post-traumatic sternal and costal injuries and lymphadenopathy of thoracic lymph nodes being the largest group⁽¹⁻¹⁰⁾. The objective of the present study is to discuss the usefulness of sonography in the diagnostics of noncancerous lesions of the chest wall.

1. Developmental anomalies are mostly found in children and young adults^(9,11-16). The most common defects are sternal and costal variations, present in approximately one third of patients in this age group⁽¹²⁾. The conditions encountered in the anterior chest wall include asymptomatic malformations manifesting as chondral, costal or sternal asymmetry, such as aplasia, hypoplasia, fused ribs or cartilages, increased angularity of the costal cartilage or rib, rib clefts, supernumerary costal cartilages and ribs (Fig. 1). Sometimes, spiked ends of the floating ribs may cause localized pain on rapid movements of the trunk (Fig. 2). Such anomalies are easily identified on ultrasound^(9,17). More serious thoracic deformations, however, such as pectus carinatum or pectus excavatum compressing blood vessels and the respiratory tract, frequently with concomitant kyphoscoliosis, require volume imaging modalities, such as CT or MRI^(11–13). In the sternum, the most common developmental variations include elongated or forked xiphoid process. Persistent developmental fissures or foramina may also be present (Fig. 3). Less frequently, suprasternal bones (ossicles) are found over the suprasternal notch^(16,17). Congenital malformations of the scapula range from its complete absence to hypoplasia and partial duplication. Sometimes, the spine of the scapula may be improperly fused with the acromion, or the coracoid process improperly joined with the scapula. Congenital elevation of the scapula (Sprengel deformity) is commonly accompanied by anomalies in cervicothoracic vertebrae⁽¹⁸⁻²⁰⁾. Muscular defects tend to be less frequent. They may manifest as aplasia, hypoplasia or hypertrophy of a given muscle or muscle set, or even the presence of additional muscles. Poland syndrome is a well-known anatomical deformity, involving unilateral underdevelopment or absence of the chest muscle, typically with coexisting ipsilateral cutaneous syndactyly⁽²¹⁻²³⁾.

 Post-traumatic conditions of the chest wall are frequent, and they are easily identified on ultrasound. Blunt chest trauma typically results with rib fractures, which account for at least 50% of all chest injuries⁽³⁾. Only 10–60% of rib injuries are visible on plain film

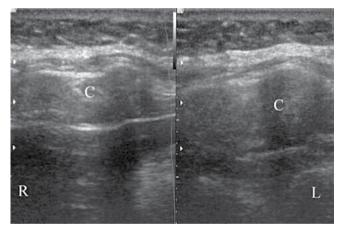

Fig. 1. Comparative sonogram of costal arches. Costal cartilages (c), thicker on the left side (L)

radiography^(2,6,7-9,24). Sonography is especially helpful in diagnosing occult fractures where no direct injury occurred, where bone dislocation is absent, or where it is costal cartilage that is fractured^(2,4,7,25). Breaks show on ultrasound as linear cortical discontinuity (Fig. 4), sometimes with a very slight, step-like, dislocation present. When the discontinuity is more prominent, there may be an acoustic shadow visible deep to its posterior border, customarily referred to as the lighthouse or chimney phenomenon (Fig. 5). An additional sign may be the presence of a hematoma at the anterior contour of the break (Fig. 6). Ultrasound is also used to check for the formation of a fibrocartilage callus (Fig. 7). It also helps to detect potential coexisting injuries, such as a pleural hematoma, pneumothorax or pulmonary contusion^(5,6,8,9,24). Ultrasound is more efficient than conventional radiography in the detection of sternal fractures following different types of trauma (Fig. 8)^(9,26-29). The identification of sternal and costal injuries caused by CPR intervention may be particularly interesting (Fig. 9)⁽²⁶⁾, as in such cases the pain in the anterior chest wall experienced by the patient tends to be misattributed to cardiac etiology, posing a diagnostic

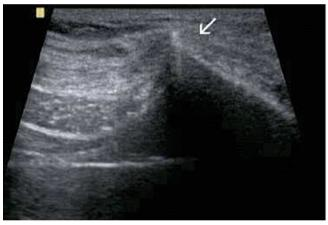

Fig. 2. End of rib 11, pointed like a spike (arrow), compresses adjacent soft tissues, causing localized pain

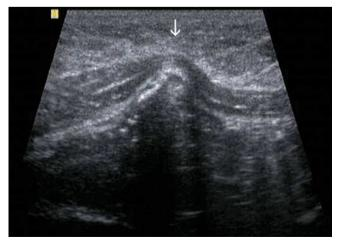

Fig. 3. Ventrally deviated xiphoid process (arrow), which caused the patient's concern

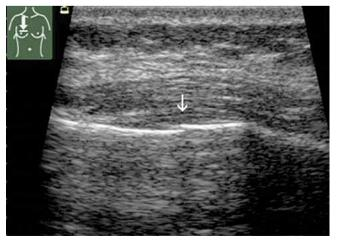

Fig. 4. Fracture of right rib 4 without dislocation (arrow)

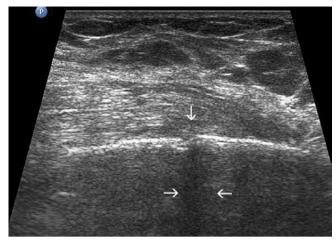

Fig. 5. Dislocated rib fracture, causing chimney phenomenon on ultrasound (arrows)

challenge for the clinician. The large majority of sternal fractures occur in its body, with the sonographic features of sternal trauma being similar to those found in rib fractures. A prompt diagnosis of fracture may be misguided when the cartilage between the manubrium and the sternal body or between the body and the xiphoid process is intact (Fig. 10). Also, the rare longitudinal or horizontal fissures present in the sternum due to developmental anomalies should be kept in mind in such cases to avoid misinterpretation⁽¹⁶⁾. Ultrasound is very helpful in diagnosing abnormalities of the sternoclavicular joints. All anterior or posterior subluxations of the sternoclavicular ends, which are very challenging to diagnose with plain film radiography, are easily identified on ultrasound (Fig. 11)⁽³⁰⁻³³⁾. Intraoperative ultrasound is also extremely valuable as a tool able to confirm whether closed reduction has been successful or not⁽³⁰⁾. Ultrasound findings of fracture-separation of the growth plate of the clavicular epiphysis in a 3 year-old boy have also been reported⁽³⁴⁾. Additionally, there have been isolated case reports of identification of a scapular fracture on ultrasound^(35,36) The modality is also useful for visualizing post-traumatic chest wall or pleural cavity hematomas. Similarly, the value of sonographic examination has been demonstrated for the diagnosis of pneumothorax^(3,6,8,9).

- 3. US may be by the imaging modality of choice in complications of the chest wall following thoracoscopy and thoracotomy. The prevalence of sternotomy complications has been estimated at 0.5–5%⁽³⁷⁻³⁹⁾. The fairly common infected sternotomy wound with purulent drainage, including inflamed bone, is quite easy to diagnose on ultrasound (Fig. 12), even though the diagnosis of these complications involving anterior mediastinum is traditionally performed with CT⁽³⁷⁾. Additionally, ultrasound permits an accurate diagnosis of sternal instability due to the absence of proper bone healing following sternotomy⁽⁴⁰⁾.
- 4. Degenerative lesions in the sternoclavicular or sternocostal joints are easy to find on ultrasound, as they pres-

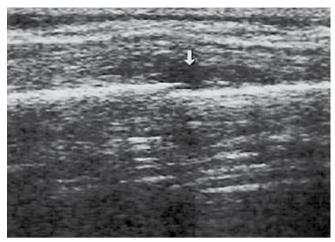

Fig. 6. Hematoma (arrow) visible at the break

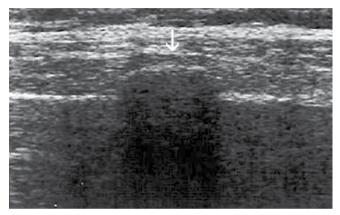

Fig. 7. External fibrocartilage callus on healing rib (arrow,) 30 days after rib fracture

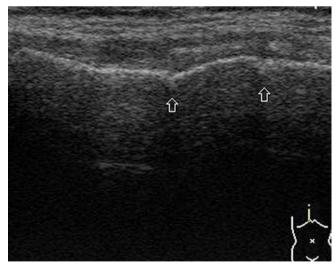

Fig. 8. Double fracture of the sternal body (arrows) caused by seat belt compression

ent with narrowed joint space and marginal osteophytes, accompanied by distended joint capsule⁽⁹⁾ (Fig. 13).

5. Inflammatory responses in rheumatic diseases quite commonly involve chondral, osseous and articular ele-

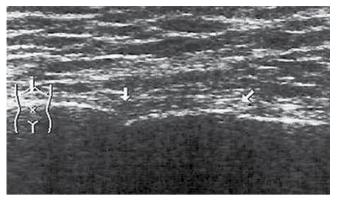

Fig. 9. Double fracture of the sternal body caused by CPR

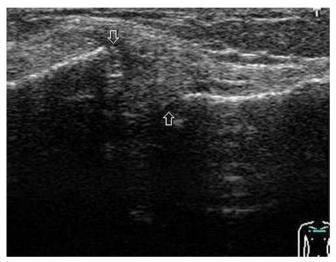

Fig. 11. Anterior subluxation of the sternal end of the right clavicle. Arrows indicate dislocation distance

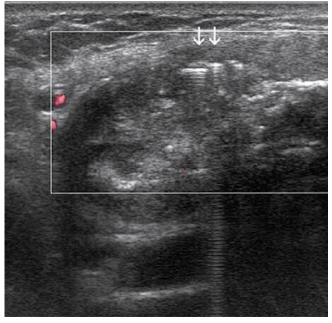

Fig. 12. Sternal wound infection after sternotomy. Extensive sternal bone destruction where metal sutures were placed (arrows)

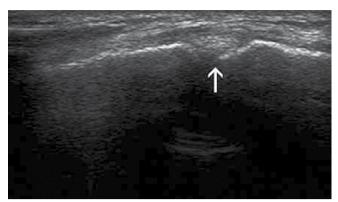

Fig. 10. The site where the manubrium and the sternal body are joined (arrow) – occasionally misdiagnosed as fracture

ments of the chest, yet they are rarely the subject of sonographic investigation (Fig. 14)⁽⁴¹⁻⁴⁴⁾. The listed studies are concerned with the so-called Tietze syndrome (osteochondritis), characterized by the inflammation of the cartilage of one or more of the upper ribs (costochondral junction). In this condition, sonographic features may be elusive, commonly limited to the heterogeneity of the cartilage, leading to the occurrence of an acoustic shadow. The most characteristic lesions show thickened cartilage with hazy-looking borders and accompanying edema of the adjacent soft tissue. Another rare condition of similar location is SAPHO (synovitis-acne-pustulosishyperostosis-osteotitis), yet as to date, ultrasound has not found its application in this disease entity^(45,46).

Infectious lesions in the chest wall are uncommon, and when present tend to be situated in the sternoclavicular joints. They account for approximately 1% of all joint infections and typically affect drug users^(9,44,47). Chest wall tuberculosis is a rare, yet occasionally encountered entity, which involves the thoracic skeleton (Fig. 15).

According to Meuwly et al.^(5,48), the slipping rib syndrome is not as much a rare, as relatively poorly recognized condition. It manifests by pain experienced in the vicinity of the costal arch, e.g. when coughing or lifting heavy objects. It results from costochondral hypermobility, whereby an inferiorly located cartilage slips onto a superiorly located one, causing nerve irritation in this area. The 7 upper sets of ribs are strongly connected directly to the sternum through sternocostal joints, whilst cartilages of rib 8, 9 and 10 are joined to each other by bands of loose fibrous tissue. This is where roof tile-like arrangement of cartilages may occur. The Valsalva maneuver performed by the patient during an ultrasound exam helps to induce such a setup, facilitating correct diagnosis. A linear transducer should then be placed in a position transverse to the course of the last cartilages^(5,48) (Fig. 16).

6. Noncancerous soft tissue lesions of the chest wall, such as enlarged lymph nodes, injured muscles, hematomas, abscesses, fissures, scars or foreign bodies are easily identified on ultrasound, just like other superficially located structures and organs^(5,6,8,9,24,44,49,50).

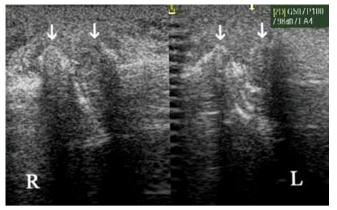

Fig. 13. Marked degenerative lesions in sternoclavicular joints. Arrows indicate marginal osteophytosis

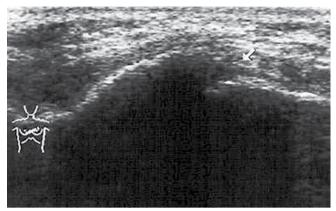

Fig. 14. Destructive lesions accompanied by ossification found at the interface of the manubrium and the sternal body (arrow) in a patient suffering from ankylosing spondylitis

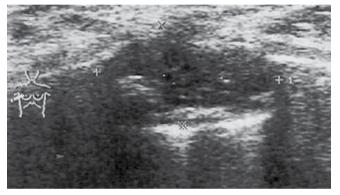

Fig. 15. *Extensive rib destruction caused by TB found in a 54-year old female farmer*

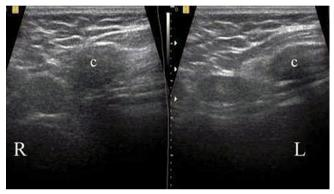

Fig. 16. Slipping rib syndrome. Comparative sonogram showing dislocation of right rib 8 slipping towards rib 7 (R), revealed during Valsalva maneuver . No such effect was demonstrated on the left side while performing the same maneuver (L).

Authors declare no financial or personal links t any persons or or-

Summary

Based on the literature of the subject and the authors' own experience, ultrasound may safely be assumed as the modality of choice for the diagnosis of a wide range of noncancerous pathological conditions involving the chest wall.

References

- Saito T, Kobayashi H, Kitamura S: Ultrasonographic approach to diagnosing chest wall tumors. Chest 1988; 94: 1271–1275.
- Griffith JF, Rainer TH, Ching AS, Law KL, Cocks RA, Metrweli C: Sonography compared with radiography in revealing acute rib fracture. AJR Am J Roentgenol 1999; 173: 1603–1609.
- Wicky S, Wintermark M, Schnyder P, Capasso R, Denys A: Imaging of blunt chest trauma. Eur Radiol 2000; 10: 1524–1538.
- Malghem J, Vande Berg B, Lecouvet FE, Maldague B: Costal cartilage fractures as revealed on CT and sonography. AJR Am J Roentgenol 2001; 176: 429–432.
- Meuwly JY, Gudinchet F: Sonography of the thoracic and abdominal walls. J Clin Ultrasound 2004; 32: 500–510.
- Mathis G: Thoraxsonography part 1: Chest wall and pleura. Praxis 2004; 93: 615–621.

ganizations that may adversely affect the content of this publication or claim rights thereto.

Conflict of interest

- Smereczyński A, Gałdyńska M, Bojko S, Lubiński J: Kliniczna przydatność ultrasonografii w wykrywaniu złamań żeber. Ultrasonografia 2008; 33: 28–32.
- Dietrich CF, Mathis G, Cui XW, Ignee A, Hocke M, Hirche TO: Ultrasound of the pleurae and lungs. Ultrasound Med Biol 2015; 41: 351–365.
- 9. Lee RK, Griffith JF, Ng AW, Sitt JC: Sonography of the chest wall: A pictorial essay. J Clin Ultrasound 2015; 43: 525–537.
- Carter BW, Benveniste ME, Betancourt SL, de Groot PM, Lichtenberger JP, Amini B *et al.*: Imaging evaluation of malignant chest wall neoplasms. Radiographics 2016; 36: 1285–1306.
- Donnelly LF, Taylor CNR, Emery KH, Grody AS: Asymptomatic, palpable, anterior chest wall lesions in children: is cross-sectional imaging necessary? Radiology 1997; 202: 829–831.

- Donnelly LF, Frush DP: Abnormalities of the chest wall in pediatric patients. AJR Am J Roentgenol 1999; 173: 1595–1601.
- Donnelly LF: Use of three-dimensional reconstructed helical CT images in recognition and communication of chest wall anomalies in children. AJR Am J Roentgenol 2001; 177: 441–445.
- Glass RB, Norton KI, Mitre SA, Kang E: Pediatric ribs: a spectrum of abnormalities. Radiographics 2002; 22: 87–104.
- Kryger M, Kosiak W, Batko T: Żebro dwudzielne diagnostyka z wykorzystaniem ultrasonografii. Opis przypadku. J Ultrason 2013; 13: 446–450.
- Yekeler E, Tunaci M, Tunaci A, Dursun M, Acunas G: Frequency of sternal variations and anomalies evaluated by MDCT. AJR Am J Roentgenol 2006; 186: 956–960.
- Trinavarat P, Riccabona M: Potential of ultrasound in the pediatric chest. Eur J Radiol 2014; 83: 1507–1518.
- Williams MS: Developmental anomalies of the scapula the "omo"st forgotten bone. Am J Med Gent 2003; 120A: 583–587.
- Simanovsky N, Hiller N, Simanovsky NH: Partial duplication of the scapula. Skeletal Radiol 2006; 35: 696–698.
- Silva RT, Hartmann LG, Laurino CT, Biló JP: Clinical and ultrasonographic correlation between scapular dyskinesia and subacromial space measurement among junior elite tennis players. Br J Sports Med 2010; 44: 407–410.
- Fokin AA, Robicsek F: Poland's syndrome revisited. Ann Thorac Surg 2002; 74: 2218–2225.
- 22. Watfa W, di Summa PG, Raffoul W: Bipolar latissimus dorsi transfer through a single incision: first key-step in Poland syndrome chest deformity. Plast Reconstr Surg Glob Open 2016; 4: e847.
- Sferlazza SJ, Cohen MA: Poland's syndrome: a sonographic sign. AJR Am J Roentgenol 1996; 167: 1597.
- Chan SS: Emergency bedside ultrasound for the diagnosis of rib fractures. Am J Emerg Med 2009; 27: 617–620.
- Lee WS, Kim YH, Chee HK, Lee SA: Ultrasonographic evaluation of costal cartilage fractures unnoticed by the conventional radiographic study and multidetector computed tomography. Eur J Trauma Emerg Surg 2012; 38: 37–42.
- Smereczyński A, Gabriel J: Złamania mostka w obrazach USG. Pol Przegl Radiol 1996; 61: 216–218.
- Jin W, Yang DM, Kim HC, Ryu KN: Diagnostic values of sonography for assessment of sternal fractures compared with conventional radiography and bone scans. J Ultrasound Med 2006; 25: 1263–1268.
- You JS, Chung YE, Kim D, Park S, Chung SP: Role of sonography in the emergency room to diagnose sternal fractures. J Clin Ultrasound 2010; 38: 135–137.
- Racine S, Drake D: BET 3: Bedside ultrasound for the diagnosis of sternal fracture. Emerg Med J 2015; 32: 971–972.
- Siddiqui AA, Turner SM: Posterior sternoclavicular joint dislocation the value of intra-operative ultrasound. Injury 2003; 34: 448–453.
- Ferri M, Finlay K, Popowich T, Jurriaans E, Friedman L: Sonographic examination of acromioclavicular and sternoclavicular joints. J Clin Ultrasound 2005; 33: 345–355.
- Smereczyński A, Bojko S, Gałdyńska M, Lubiński J: Badanie USG w diagnostyce przemieszczenia stawu mostkowo-obojczykowego. Ultrasonografia 2007; 29: 40–44.

- Blakeley CJ, Harrison HL, Siow S, Hashemi K: The use of bedside ultrasound to diagnose posterior sterno-clavicular dislocation. Emerg Med 2011; 28: 542.
- Sferopoulos NK: Fracture separation of the medial clavicular epiphisis: ultrasonography findings. Arch Othop Trauma Surg 2003; 123: 367-369.
- McCrady BM, Schaefer MP: Sonographic visualization of a scapular body fracture: a case report. J Clin Ultrasound 2011; 39: 466–468.
- Grzanka P: Diagnostyka radiologiczna. 61-letni mężczyzna ze stanem podgorączkowym po urazie klatki piersiowej. Med Prakt 2012; 11: 85–87.
- Li AE, Fishman EK: Evaluation of complications after sternotomy using single- and multidetector CT with three-dimensional volume rendering. AJR Am J Roentgenol 2003; 181: 1065–1070.
- Douville EC, Asaph JW, Dworkin RJ, Handy JR Jr, Canepa CS, Grunkemeier GL *et al.*: Sternal preservation: a better way to treat most sternal wound complications after cardiac surgery. Ann Thorac Surg 2004; 78: 1659–1664.
- Strecker T, Rösch J, Horch RE, Weyand M, Kneser U: Sternal wound infections following cardiac surgery: risk factor analysis and interdisciplinary treatment. Heart Surg Forum 2007; 10: E366–E371.
- Al-Ansary D, Waddington G, Adams R: Measurement of non-physiological movement in sternal instability by ultrasound. Ann Thorac Surg 2007; 83: 1513–1516.
- 41. Martino F, D'Amore M, Angelelli G, Macarini, Cantatore FP: Echographic study of Tietze's syndrome. Clin Rheumatol 1991; 10: 2–4.
- Choi YW, Im JG, Song CS, Lee JS: Sonography of the costal cartilage: normal anatomy and preliminary clinical application. J Clin Ultrasound 1995; 23: 243–250.
- Kamel M, Kotob H: Ultrasonographic assessment of local steroid injection in Tietze's syndrome. Br J Rheumatol 1997; 36: 547–550.
- Chira R, Chira A, Mircea PA: Thoracic wall ultrasonography normal and pathological findings. Pictorial essay. Med Ultrason 2011; 13: 228–233.
- 45. Rukavina I: SAPHO syndrome: a review. J Child Orthop 2015; 9: 19–27.
- 46. Duan N, Chen X, Liu W, Wang J, Wang Z: Multimodal imaging findings of SAPHO syndrome with no skin lesions: a report of three cases and review of the literature. Exp Ther Med 2016; 12: 2665–2670.
- Franquet T, Giménez A, Alegret X, Sanchis E, Rivas A: Imaging findings of sternal abnormalities. Eur Radiol 1997; 7: 492–497.
- 48. Meuwly JY, Wicky S, Schnyder P, Lepori D: Slipping rib syndrome. A place for sonography in the diagnosis of a frequently overlooked cause of abdominal or low thoracic pain. J Ultrasound Med 2002; 21: 339–343.
- Lee SJ, Jacobson JA, Kim SM, Fessell D, Jiang Y, Girish G et al.: Distal pectoralis major tears. Sonographic characterization and potential diagnostic pitfalls. J Ultrasound Med 2013; 32: 2075–2081.
- Jiang J, Cui LG, Wang JR, Jiang L, Li ZQ, Zhao B: Sonographic findings of pectoralis major and its tears. Beijing Da Xue Xue Bao 2016; 18: 166–169.